Luxmi Bai Institute of Dental Sciences and Hospital,Patiala

Department of Conservative Dentistry and Endodontics

Opd no.-2O26-29587

Age/Sex-25/M

Chief complaint-Patient complains of mid line spacing in the upper front tooth region

Treatment-Midline diastema closure done by composite restoration

Case-Midline diastema closure



Pre-op

Post-op

Luxmi Bai Institute of Dental Sciences and Hospital,Patiala

Department of Conservative Dentistry and Endodontics

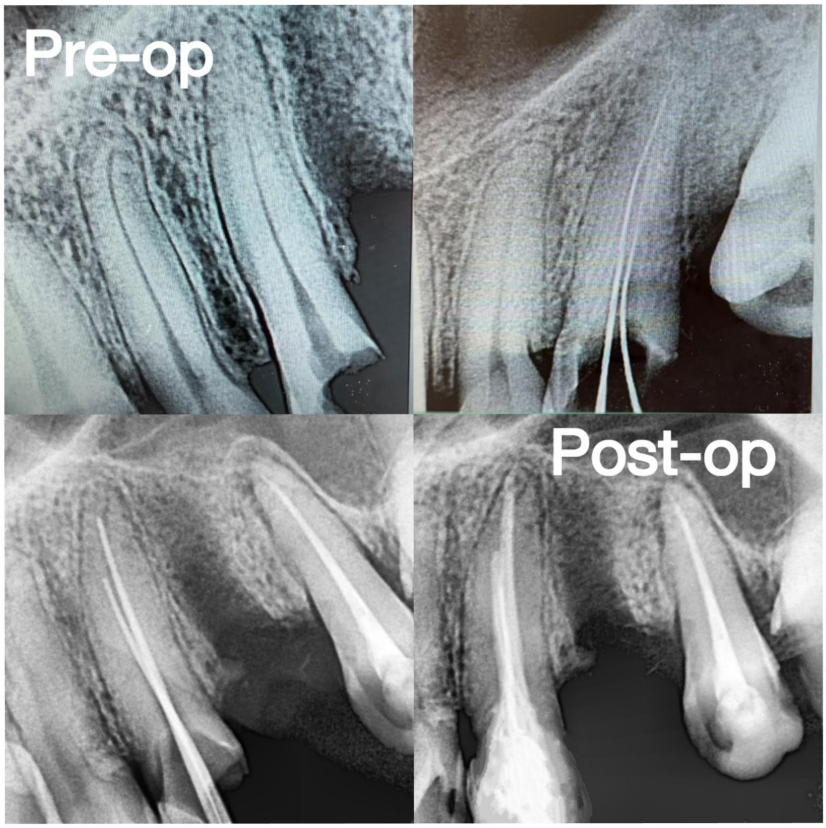
OPD no.-2O26-31276

Age/Sex-31F

Chief complaint- Patient complains of pain in the upper left front tooth region since 10 days

Procedure-Root canal treatment w.r.t upper left canine was done

Case-Canine canal variation (2 canals in maxillary canine)



Luxmi Bai Institute of Dental Sciences and Hospital,Patiala

Department of Conservative Dentistry and Endodontics

OPD no.-2O26-28906

Age/Sex-45/M

Chief complaint-Patient complains of broken tooth in upper left tooth region and wants rehabilitation

Procedure- Custom made Post-n-core procedure done followed by pfm crown w.r.t 21

Case-Custom made Post-n-core



Radiographic photograph w.r.t 21



Clinical photograph w.r.t 21