SPECIAL CASES OF MONTH OCTOBER



DEPARTMENT OF PROSTHODONTICS & CROWN AND BRIDGE

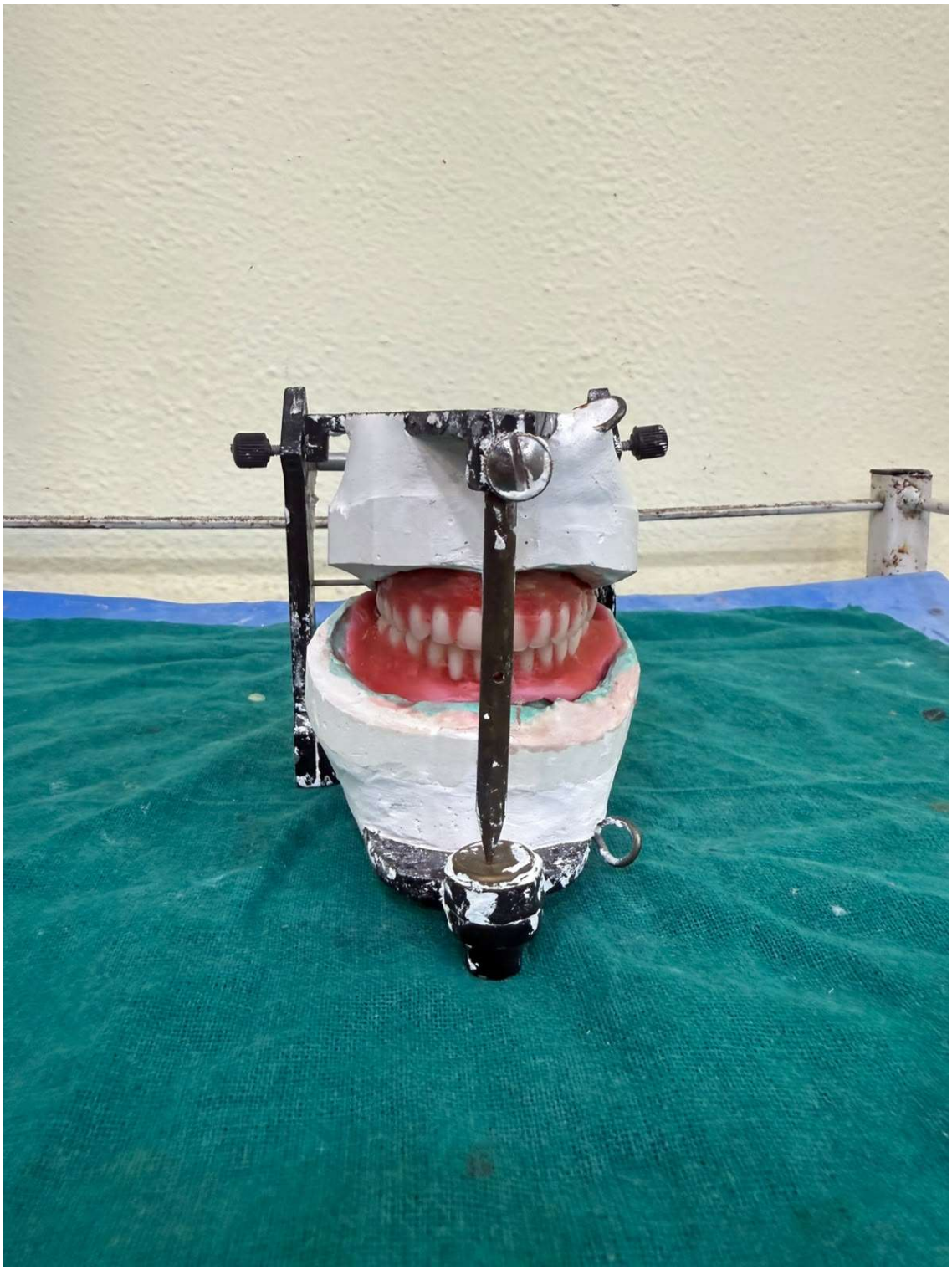
CASE-1

OPD NO.-2O26-2550

Patient reported to department of prosthodontics , crown and bridge with resorbed lower ridge

TREATMENT PLAN-

planning of neutral zone for mandibular resorbed ridge



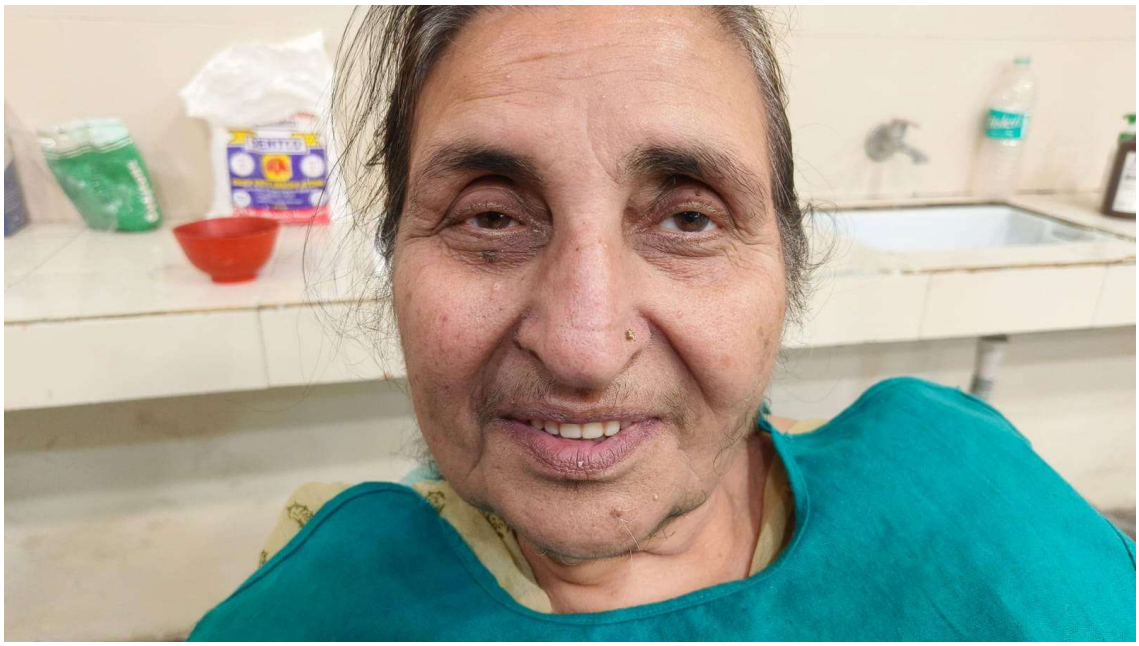


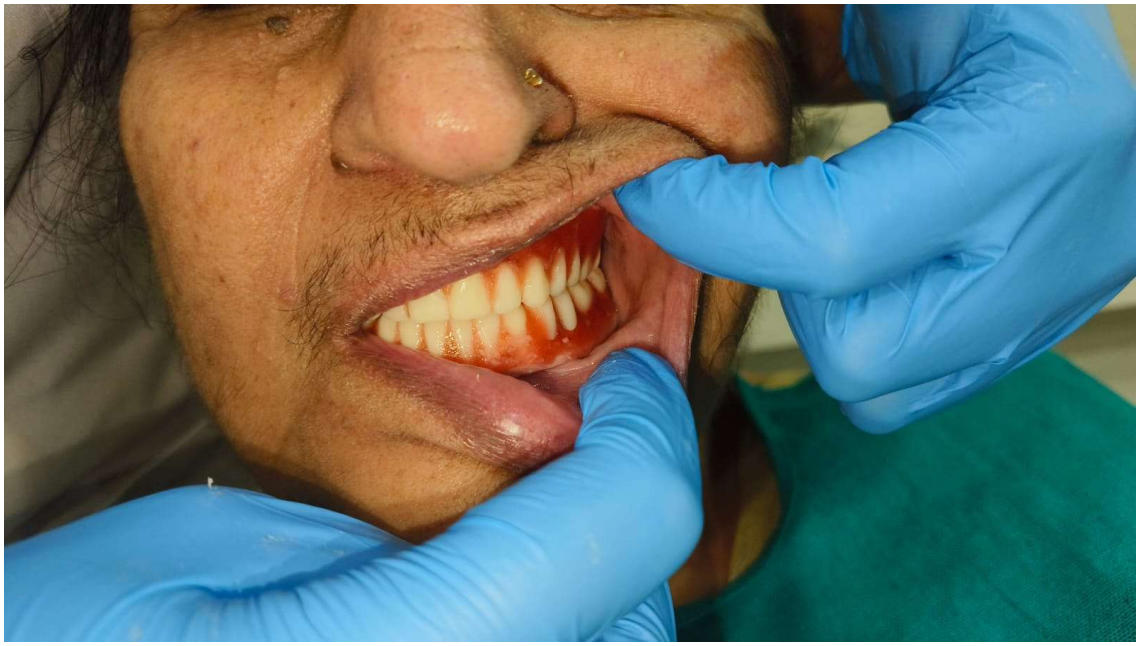












Case-2
OPD- 2O26-25561

Patient reported to department of prosthodontics , crown and bridge with knife edged lower ridge

Treatment plan –planning of modified impression technique utilizing the incorporation of a customized prefabricated metal mesh into the custom tray i.e. single step impression

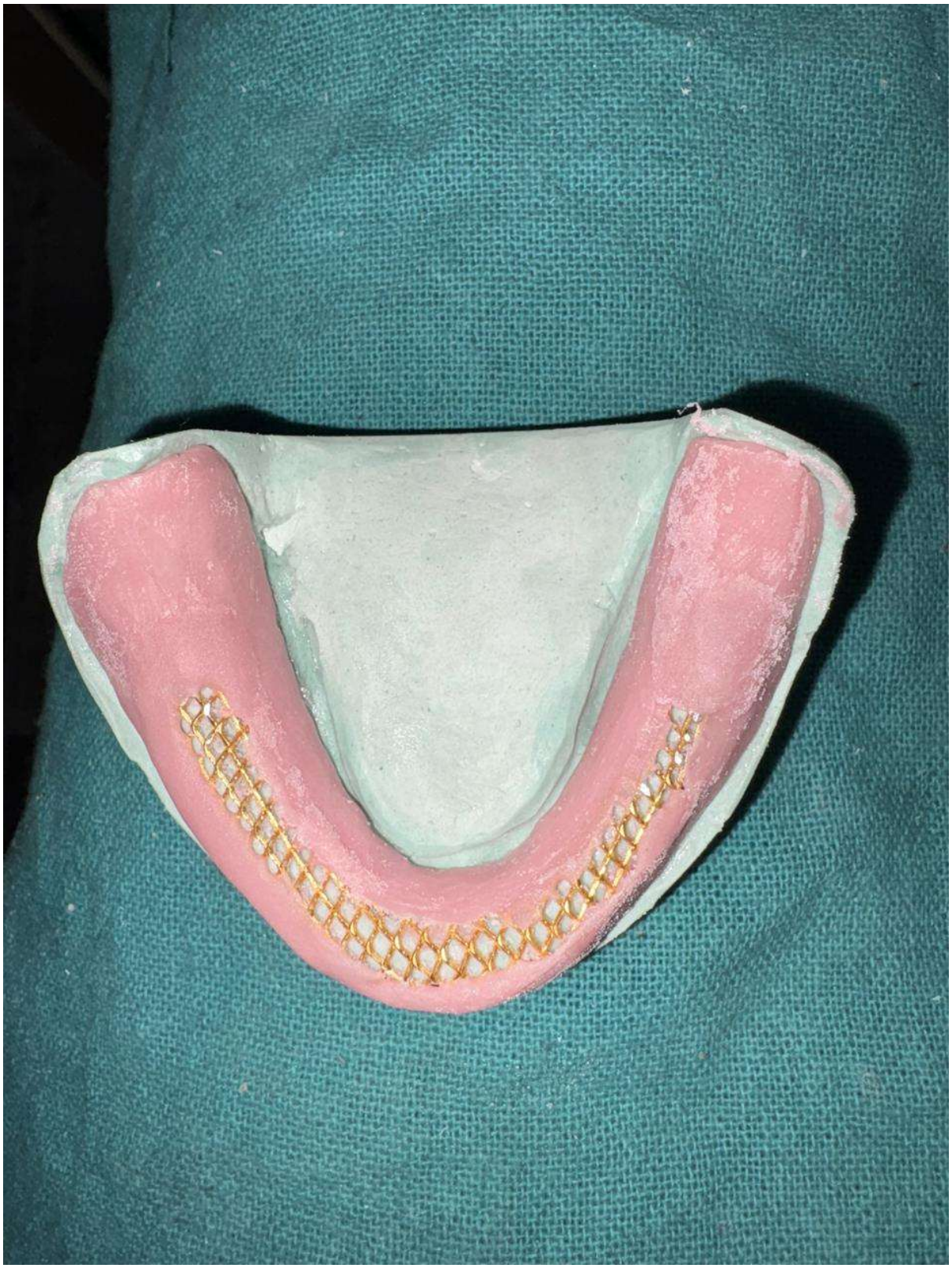
technique using polyvinyl siloxane as the impression material of choice for managing the knife-edge ridge in the mandibular arch.

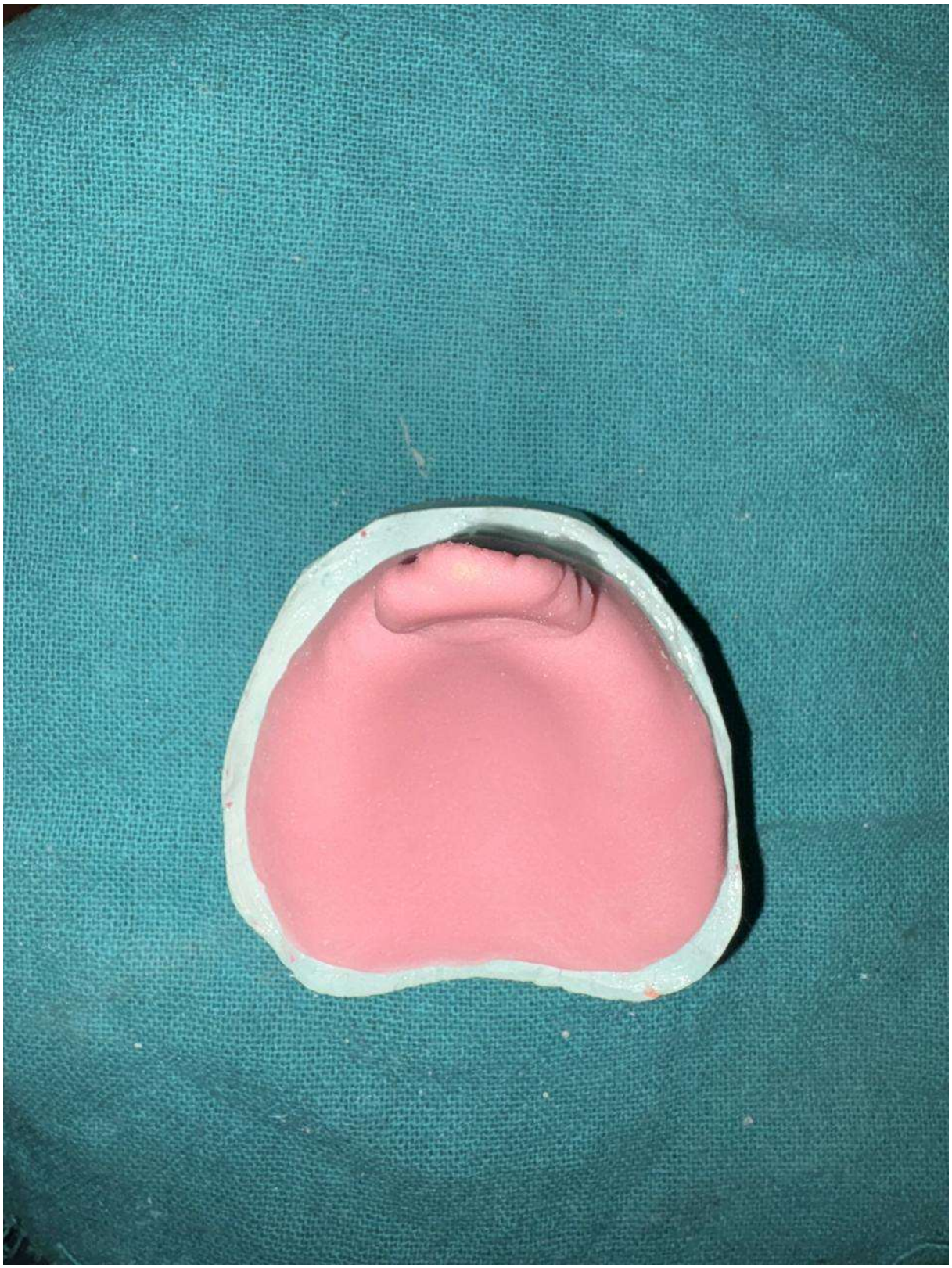


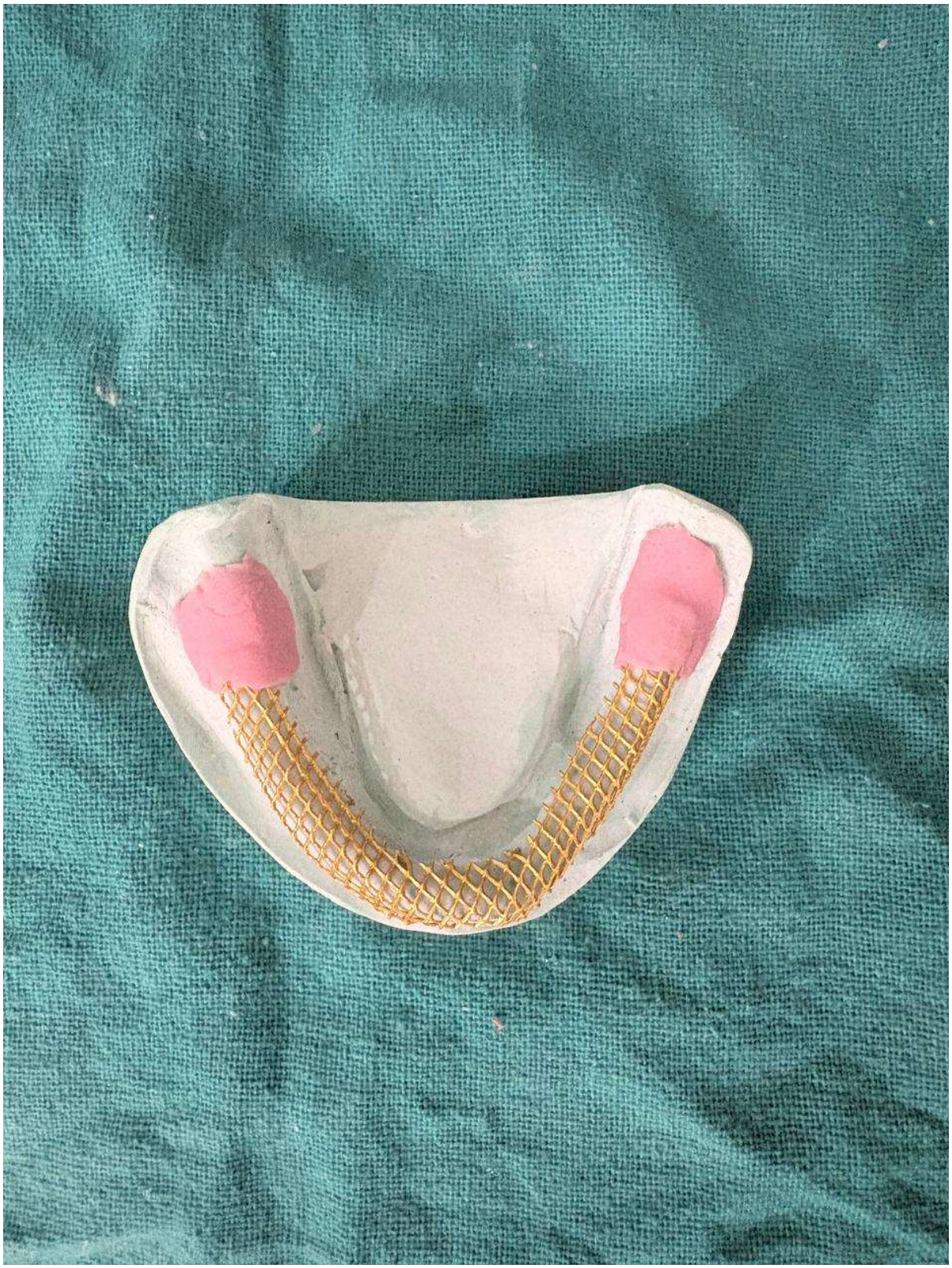




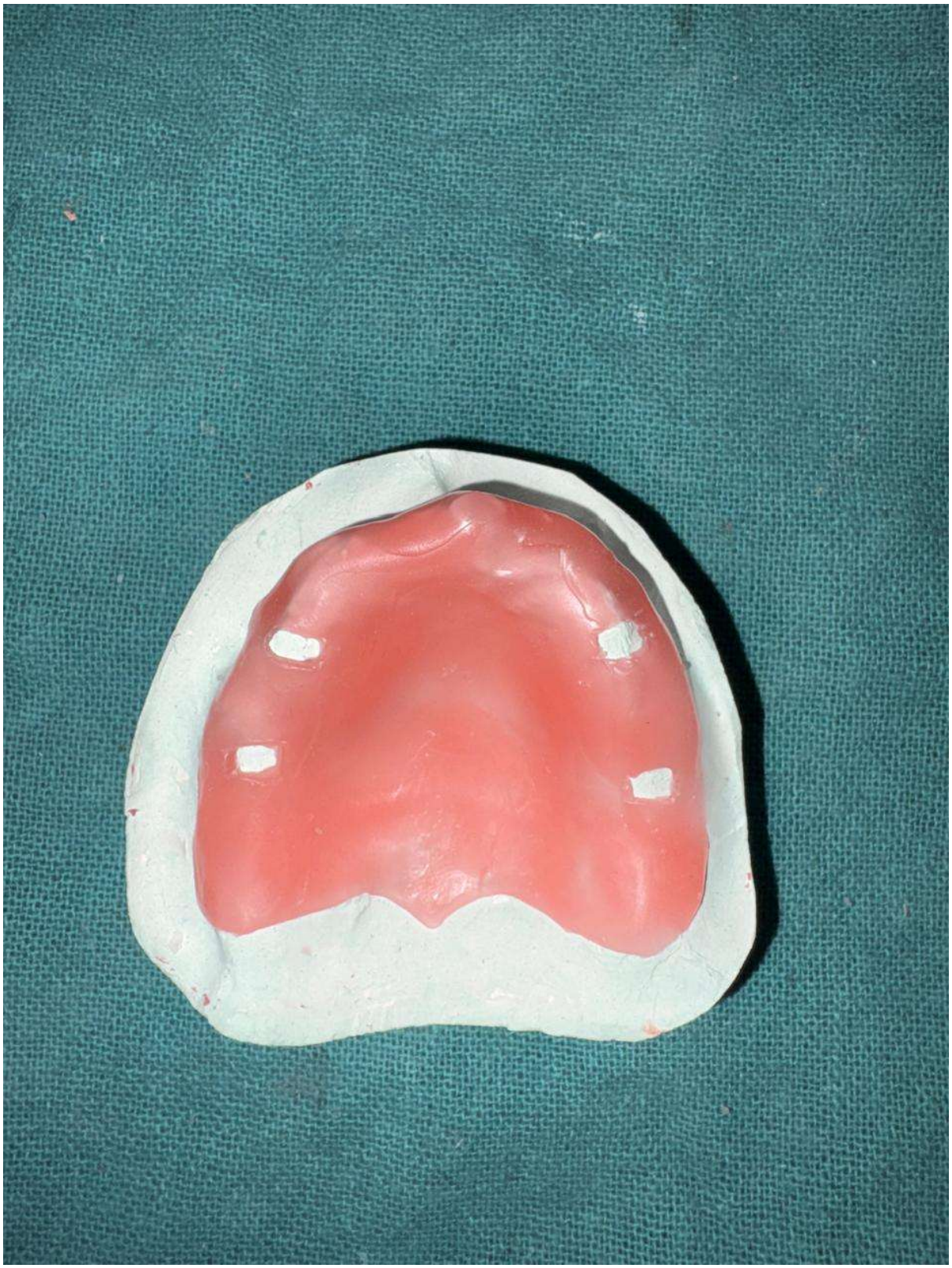




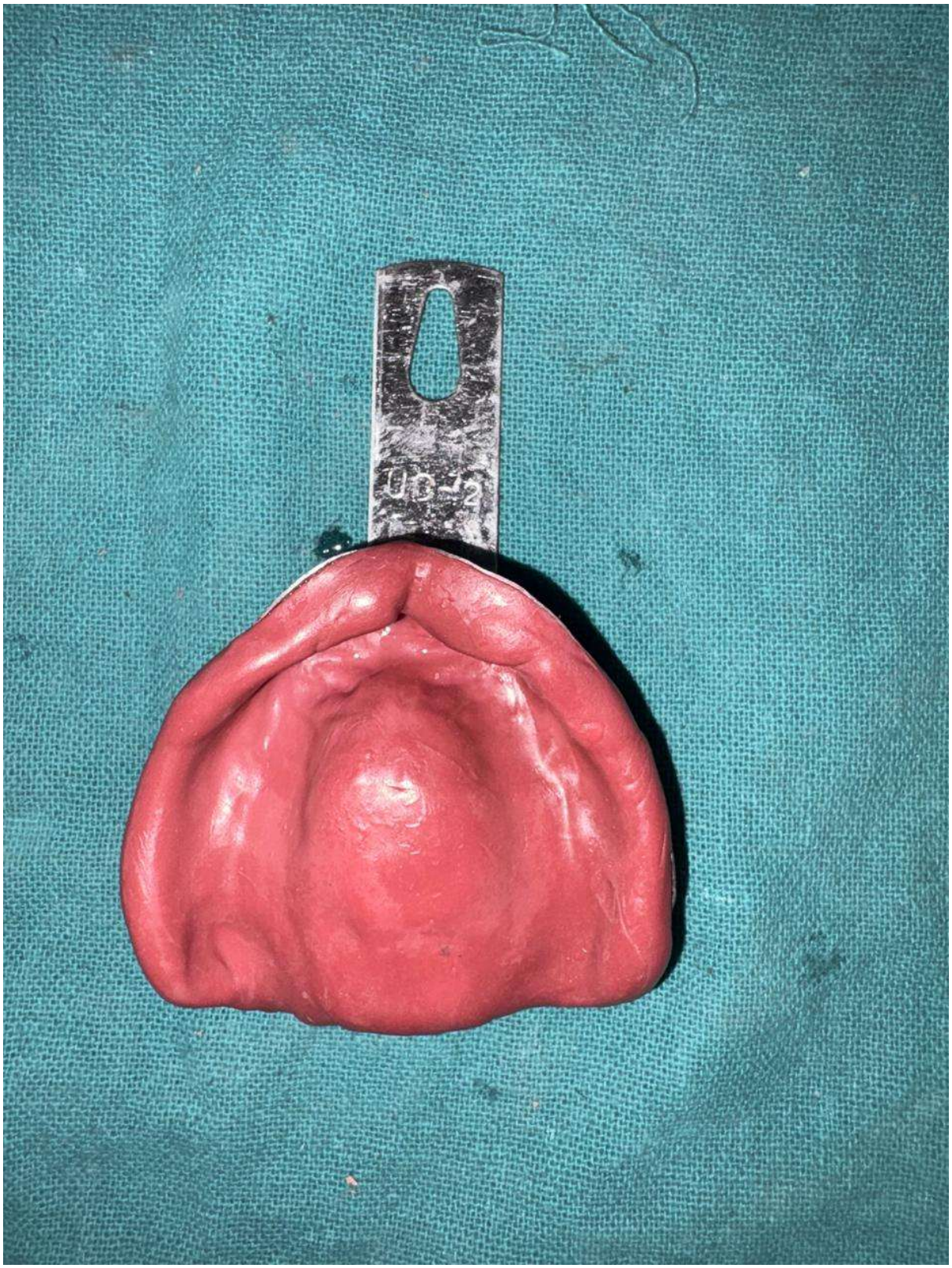









LC2


06-2

Case-3

OPD NO.-2S26-25695

PATIENT REPORTED TO THE DEPARTMENT WITH COMPLETELY EDENTULOUS MOUTH AND UPPER ANTERIOR FLABBY RIDGE

TREATMENT PLAN-

PLANNING OF COMPLETE DENTURE WITH LIGHT BODY FINAL IMPRESSION







CASE-4 OPD NO. -2O26-32322