SPECIAL CASES FOR THE MONTH OF OCTOBER (2026)

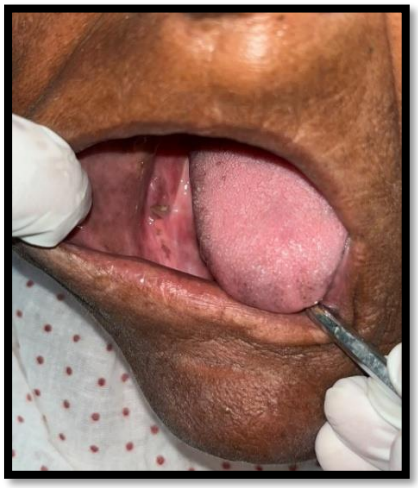
DEPARTMENT OF ORAL MEDICINE AND RADIOLOGY

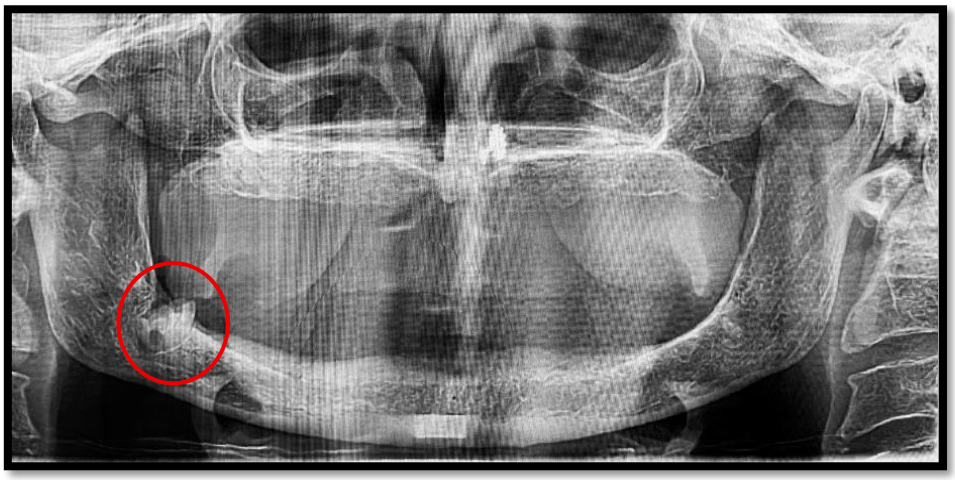
CASE-1

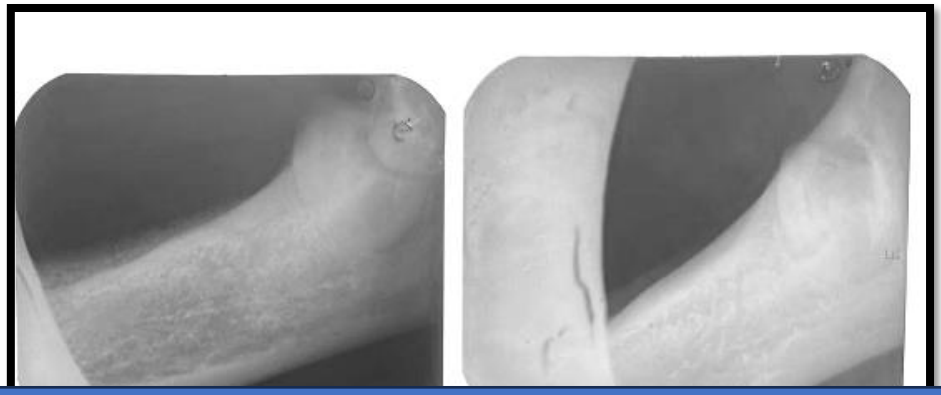
OPD NO: 2O26-28608

Patient complaints of discomfort in the lower right back tooth region since 1 week.









Radiographic DD :

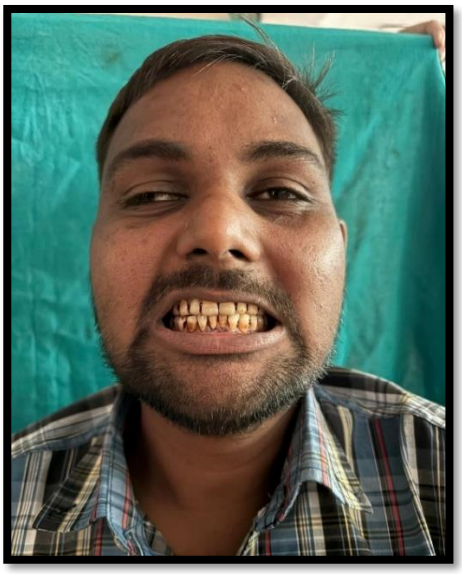
Cementoma wrt retained root stump of 48

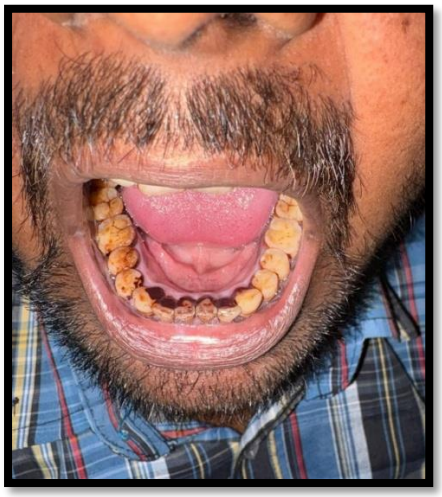
CASE-2

OPD NO: 2O26-31305

Patient complains of dirty teeth and wants cleaning.









Clinical Diagnosis:

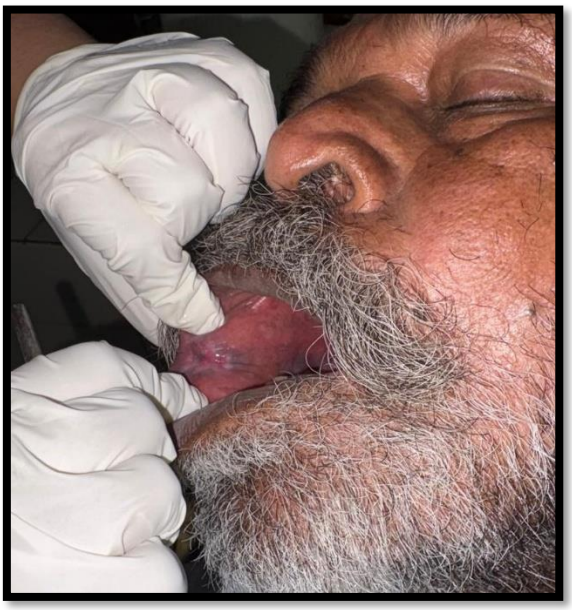
Chronic generalized periodontitis

Lichenoid reaction on the right side

CASE-3

Patient came with a chief complaint of pain in upper left back tooth region since 4 days.





Clinical Diagnosis:

Symptomatic irreversible pulpitis wrt 26

Bilateral non-homogenous Leukoplakia

CASE-4

OPD NO.: 2026-28748

Patient complaints of sensitivity in upper left back tooth region since 4-5 months.







Clinical Diagnosis:

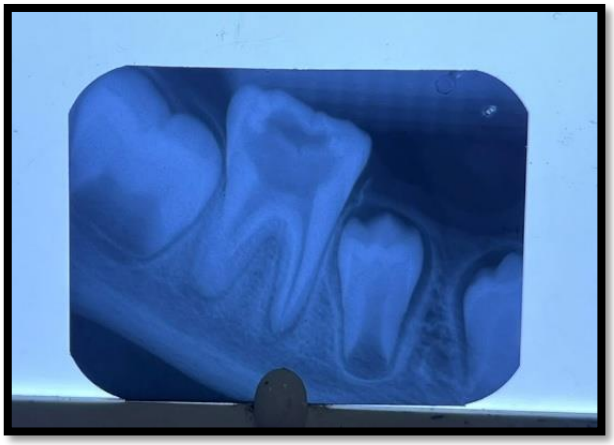
Tobacco Pouch Keratosis w.r.t right buccal mucosa and lichenoid reaction w.r.t left buccal mucosa

CASE-5



Patient complaints of pain in lower left back tooth region.





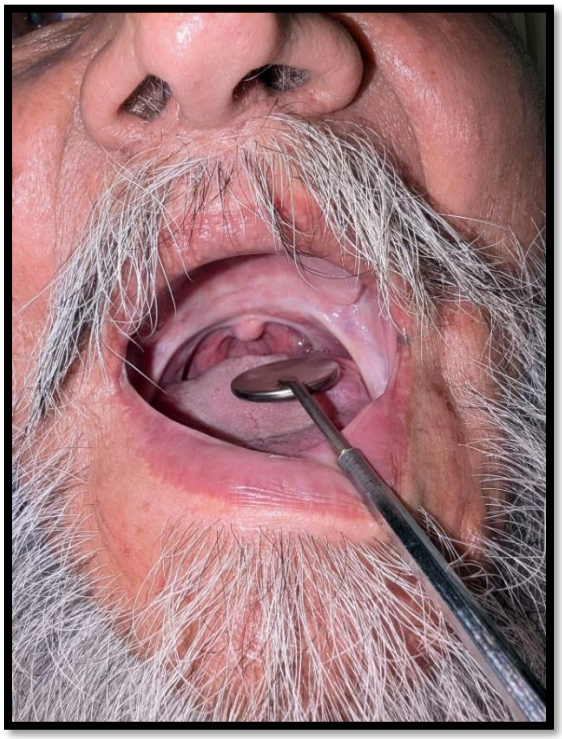
Provisional Diagnosis:

Pulp Polyp wrt 36

CASE-6



Patient complains of broken denture and wants a new set of teeth.



Clinical Finding:

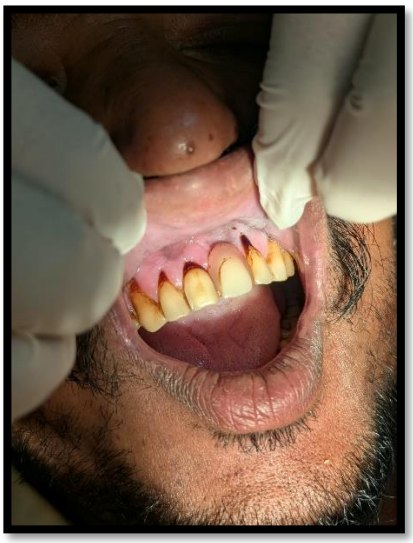
Oral Submucous Fibrosis

CASE- 7

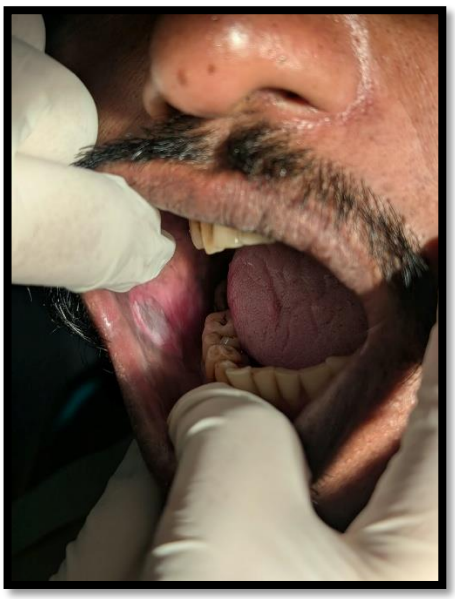
Patient complaints of swelling in left cheek region since 1 month.

The patient reported a significant increase in swelling over the preceding month.





Bony hard swelling present on the left side of cheek region on palpation




Provisional Diagnosis:

Oral submucous Fibrosis leading to oral cancer

(ulcerative proliferative lesion on the left side)

CASE- 8



Patient complains of pain in upper left back tooth region since 1 week.





Clinical Finding:

Symptomatic irreversible pulpitis wrt 27

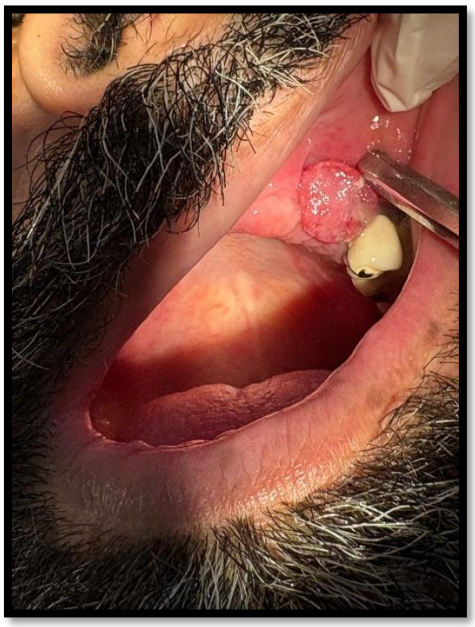
Atrophic Candidiasis in the palate

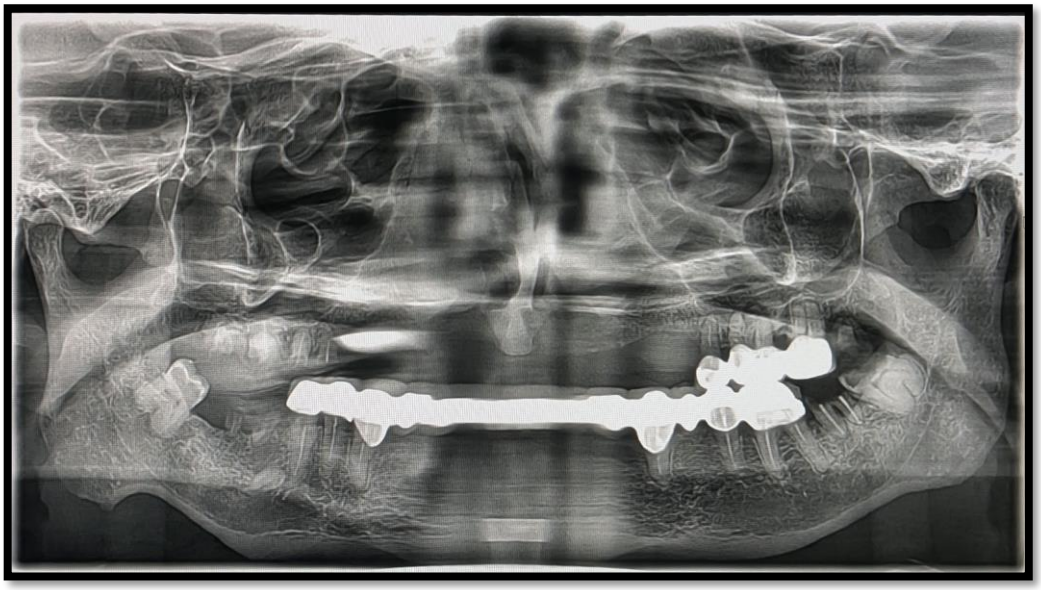
CASE-9

OPD NO.: 2026-28785

Patient wants a new set of teeth.







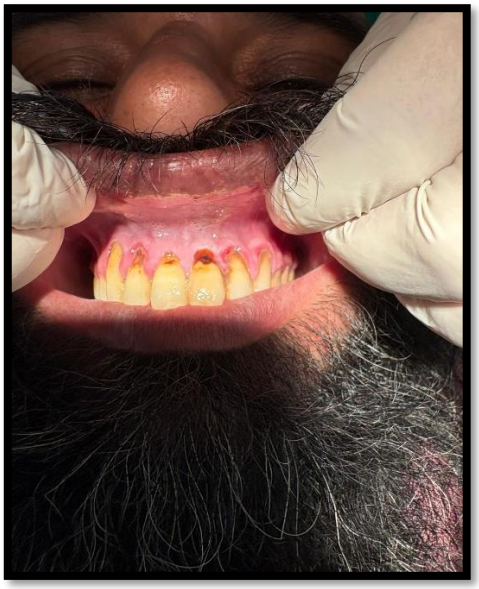
Clinical Diagnosis:

Epulis

CASE-10

Patient complaints of pain and sensitivity to heat and cold in lower left back tooth region since 3-4 days.





Clinical finding:

Tobacco Pouch Keratosis w.r.t upper front tooth region

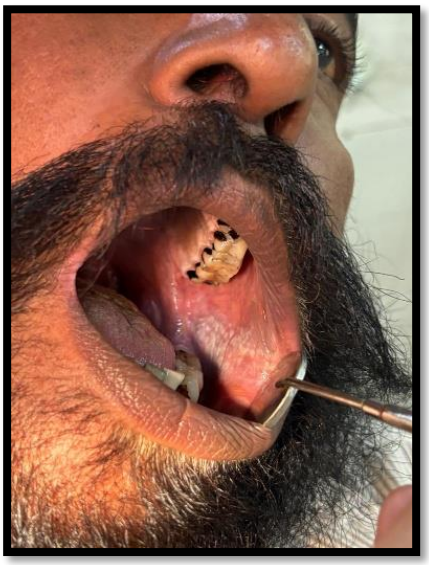
Symptomatic Irreversible pulpitis wrt 36

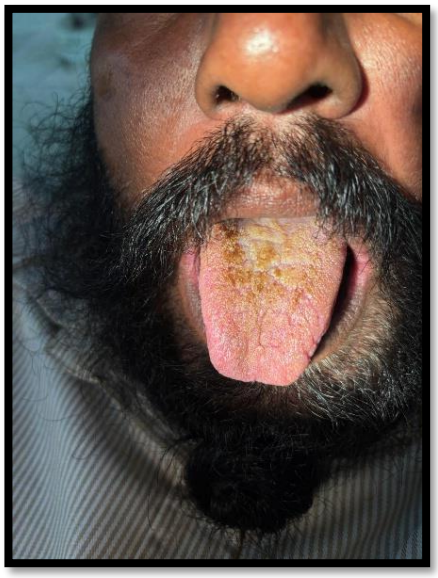
CASE-11

OPD NO: 2026-30458

Patient complains of pain in lower right back tooth region and upper right back tooth region since 1 week.







Clinical Diagnosis:

- Hairy tongue
- Homogenous Leukoplakia

CASE- 12

OPD NO.: 2O26-29812

Patient complaints of swelling in upper lip area since 1day.



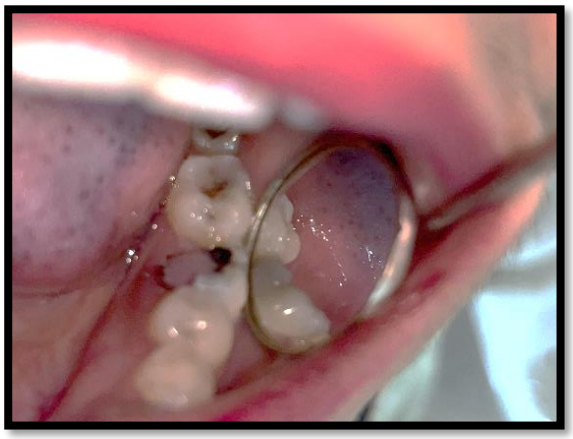
Provisional Diagnosis:

Angioneurotic Edema wrt upper lip

CASE: 13

Patient complaints of a growth in lower left back tooth region since 1 month.







Provisional Diagnosis:

Gingival Polyp wrt 36

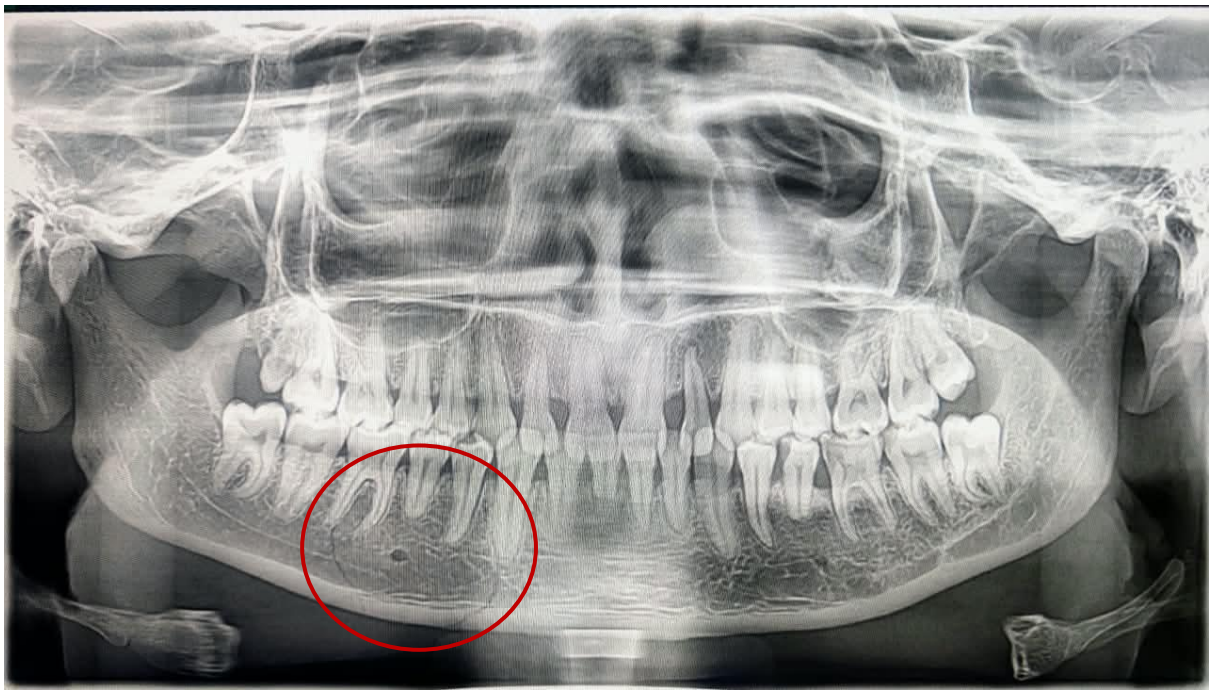
CASE- 14



OPD NO.: 2026-32322

Patient complains of inability to open the mouth.

Patient gives history of RTA 2 days back.



Final Diagnosis:

Right side Mandibular Fracture involving the Parasymphysis and Body.

CASE- 15

Name: Gurwinder Singh

Age: 40/M

Patient complains of pain in lower right back tooth region since one week.





Final Diagnosis:

Mesioangular Imapction w.r.t 48

Incidental Finding:

A rare case of Inverted Tooth wrt 28